INTERPRETING BLOOD VESSEL PATTERNS IN COLPOSCOPY

BY ANALYSIS OF 92 TRUE COLPOPHOTOGRAPHS
IN A POWERPOINT® PRESENTATION ON CD-ROM*

by V. Cecil Wright, MD
\$80.00 USD

**Microsoft® Powerpoint® program not required to view CD-ROM*



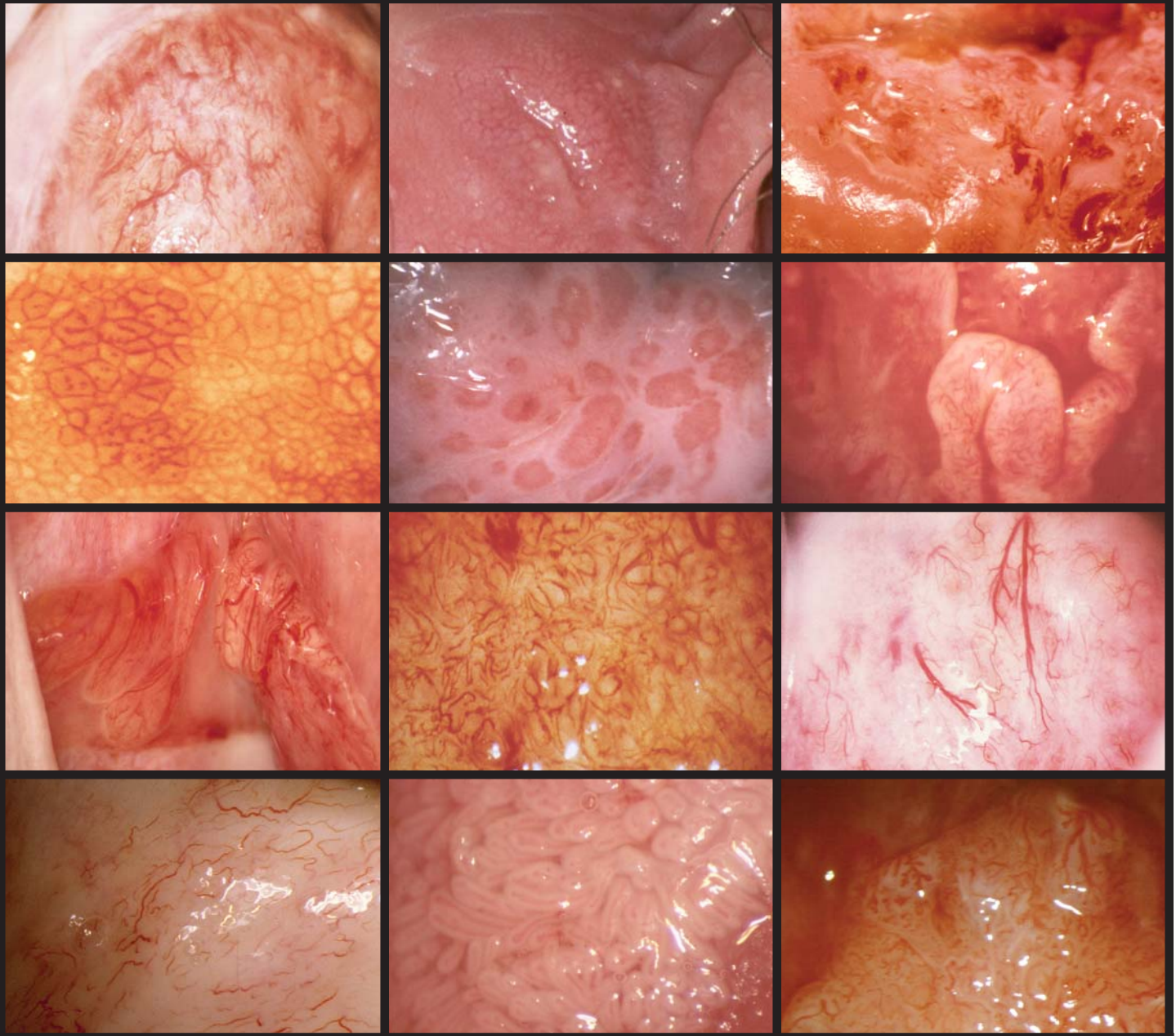

CONTENTS

Villus structures in metaplasia
Retention cysts
Prolapsing fibroids
Condylomata
Decidual tissue
Intraepithelial neoplasia - Cervix, vagina, vulva
Microinvasive and occult cancer lesions - Cervix, vagina, vulva
Adenocarcinoma in situ and adenocarcinoma
Postradiation
Post-treatment stenosis, persistent & recurrent disease
Trichomonas
Granulation tissue
Hemangiomas
Atrophy
Allergic reactions