

COMPREHENSIVE COLPOSCOPY REVIEW: CERVIX, VAGINA, VULVA AND ADJACENT SITES

**772 IMAGES (650 TRUE COLPOPHOTOGRAPHS,
34 MACROPHOTOGRAPHS,
13 CYTOLOGY, 46 HISTOLOGY, 18 SCHEMATICS)
IN A POWERPOINT® PRESENTATION ON CD-ROM***

by
V. Cecil Wright, MD
\$95.00 USD

**Microsoft®Powerpoint® program not required to view CD-ROM*



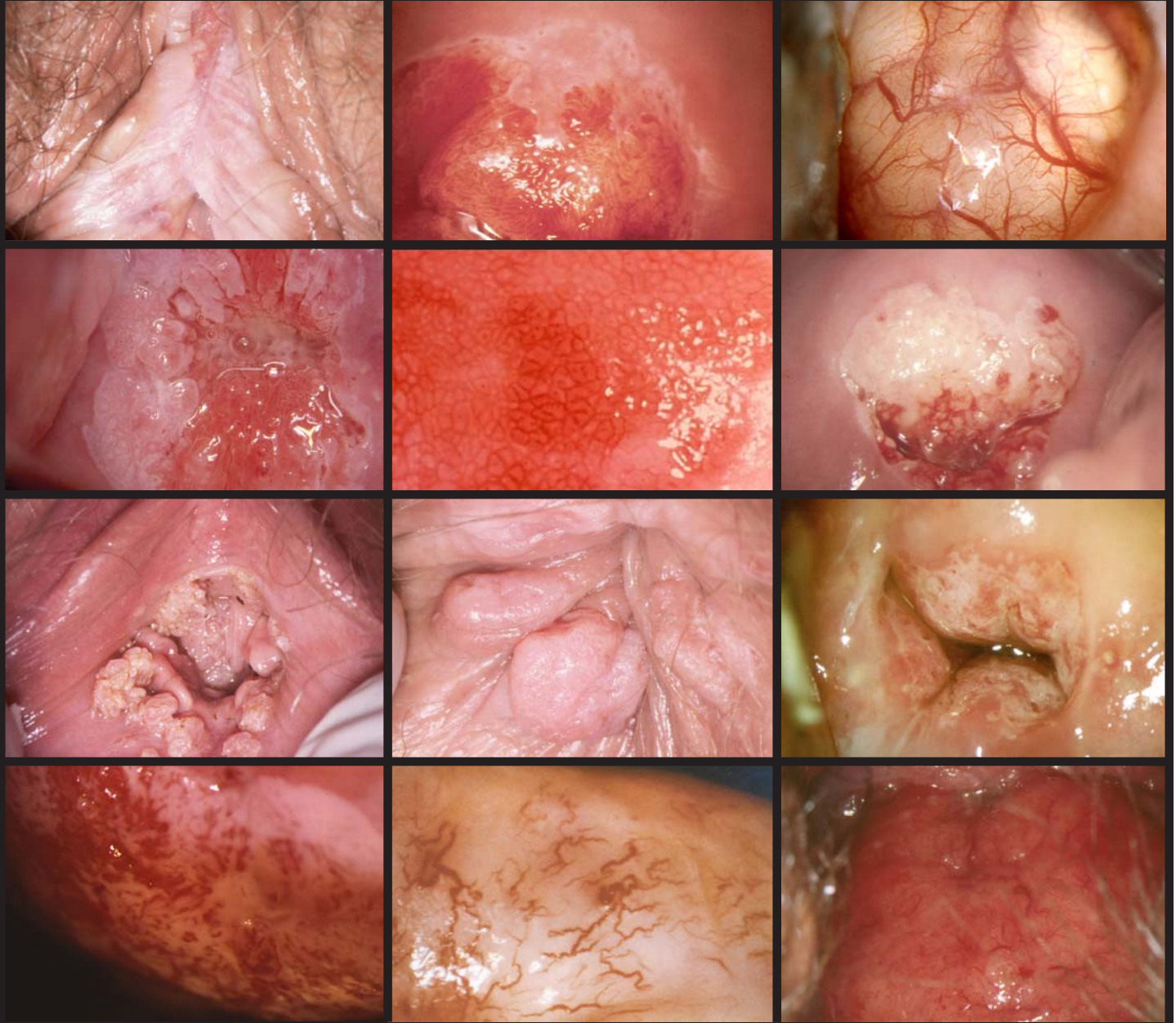

CONTENTS

Normal Cervical Anatomy and Structural Abnormalities
Epithelial Cell Types: Squamous and Columnar Epithelium
Metaplasia and the Normal Transformation Zone
Abnormal Transformation Zone and its Colposcopic Mimics
Satisfactory versus Unsatisfactory Colposcopy
Correlation of Cytology, Colposcopy and Histology in Squamous Disease with Case Studies
Colposcopy During Pregnancy in Benign, Premalignant and Malignant States
Colposcopy of Cervical Condylomata
Colposcopy of Cervical Polyps, Cysts, Fibroids, Microglandular Hyperplasia, DES and Miscellaneous Conditions
Colposcopy of Glandular Disease - AIS and Adenocarcinoma
Colposcopy of Cervix after Treatment and Persistent Disease
Differentiation Schemes for Colposcopic Features of Cervix using Surface and Vessel Characteristics
Colposcopy of Vagina in Benign, Premalignant and Malignant States
Colposcopy of Vulva and Adjacent Sites in Benign, Premalignant and Malignant States
Twelve Case Studies using 36 Different Colposcopic Images: Recognizing Colposcopic Patterns and Making the Colposcopic Judgment